



http://jctm.mums.ac.ir

Intracardiac Infection at the Tip of Hemodialysis Catheter: Life Threatening Morbidity

Hamid Hoseinikhah^{1*}, Shima Sheibani², Narges Imani³

- ¹ Cardiac Surgeon, Department of Cardiac Surgery, Emam Reza Hospital, Mashhad University of Medical Sciences, Mashhad, Iran
- ² Anesthesiologist, Department of Cardiac Surgery, Emam Reza Hospital, Mashhad University Of Medical Sciences, Mashhad, Iran
- ³ Nurse of cardiac surgery, Department of Cardiac Surgery, Emam Reza Hospital, Mashhad University of Medical Sciences, Mashhad, Iran

ARTICLEINFO

Article type: Case Report

Article history: Received: 30 Oct 2016 Revised: 08 Dec 2016 Accepted: 1 Feb 2017

Keywords: Intracardiac Infection Cardiac Surgery Chronic Renal Failure

ABSTRACT

Endocarditis and intracardiac infection have been increased recently especially in dialysis dependent renal failure patients. This is usually intractable infection to broad spectrum Antibiotic therapy and in most cases surgical intervention was necessary. We have presented 45 years old man with intracardiac infection at the tip of dialysis catheter that after catheter removal intracardiac infection was removed.

► Please cite this paper as:

Hoseinikhah H, Sheibani Sh, Imani N. Intracardiac Infection at the Tip of Hemodialysis Catheter: Life Threatening Morbidity. J Cardiothorac Med. 2017; 5(1): 547-549.

Introduction

Patients with end-stage renal disease (ESRD) usually have to use indwelling Catheter for dialysis access. Intracardiac infection and Endocarditis especially atrial infected mass and Endocarditis of Tricuspid Valve is a known complication (1, 2). This Infection is resistant to various type of Antibiotic and tend to destruct of Tricuspid Valve structure that can cause sever Regurgitation of Tricuspid Valve (1-12). Catheterrelated infection usually was seen on the tip of the Dialysis catheter, adjacent to the atrial wall or propagating from the superior vena cava at the course of catheter. With chronic use of it for Dialysis purpose potential for infection increased significantly Timely diagnosis and prompt treatment is essential although with perfect diagnosis and treatment this infection have a high mortality and morbidity (12). The purpose of this study was presentation of important morbidity of indwelling Catheter for hemodialysis usage.

Case Report

We present 45 years old man known case of Dialysis dependent of renal failure who suffered of 2 months of intractable fever at fist for his management complete sepsis work up was accomplished. Prolonged use of broad spectrum Antibiotic was attempted and multiple blood culture was given. Result of culture was not informative and patient was clinically ill and symptomatic despite of change of antibiotic regime from ceftriaxon and vancomycin to cefepime and imipnem with counsult with infectious disease department. in more evaluation of him echocardiography examination there is hyperecho mobile mass about 2*3 cm in right Atrium cavity that exactly located at the tip of Dialysis catheter in Right Atrium cavity. (Figure 1)

^{*}Corresponding author: Hamid Hoseinikhah, Department of Cardiac surgery, Emam Reza Hospital, Mashhad University of Medical Sciences, Mashhad, Iran. Tel: 09153046163; Email: Hoseinikhahh@mums.ac.ir. © 2017 mums.ac.ir All rights reserved.

This is an Open Access article distributed under the terms of the Creative Commons Attribution License (http://creativecommons.org/licenses/by/3.0), which permits unrestricted use, distribution, and reproduction in any medium, provided the original work is properly cited.

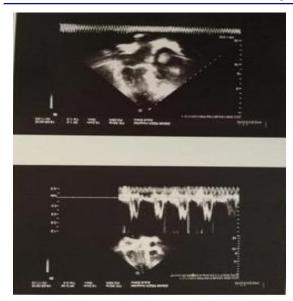

Figure 1: Echocardiographic view of mass on tip of Catheter

in assessment of Tricuspid valve there is mild Tricuspid Regurgitaion.

Patient was candidate for heart surgery. In Operating room Dialysis Catheter was removed (Figure 2).



Figure 2: Infected catheter that was removed

With median sternotomy after opening pericardium, lose adhesion was noticed in pericardial cavity and around the heart. after release of adhesions and Heparin administration Aortic and bicaval canulation was inserted and after appropriate ACT, Cardiopulmonary Bypass was initiated. with beating Heart and without hypothermia right Atrium was opened. in evaluation of RA an infected fragile hyper mobile mass was noticed at the site of removed Dialysis Catheter about 3-4 cm below of junction of SVC to RA. (Figure 3) mass was completely removed. Tricuspid valve was examined and was intact and without significant regurgitation after closure of RA weaning of him from Cardiopulmonary Bypass was easily done. Postoperative course of him was uneventful and

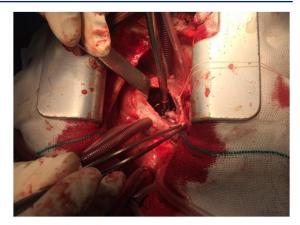

Figure 3. Echocardiographic view of mass on tip of Catheter

patient was discharged from hospital in good clinical condition and oral antibiotic regimen for 4weeks later.

Discussion

Prevalence of Endocarditis and other cardiac infection have been increased recently. many infection like tuberculosis and Brucellosis can cause such disease. today IV Drug abuser have a significant percentage of cardiac infection and Endocarditis. patients with chronic indwelling catheter have a great potential for right side cardiac valve infections. Dialysis dependent chronic renal failure have tendency for intractable cardiac infection from Dialysis catheter inserted in central venous system. systemic infections tend to involve left side of heart especially mitral valve and Aortic valve. in patient with indwelling catheter especially in dialysis dependent patients, right side heart involvement are more common. Tricuspid valve Endocarditis and other right atrium infection was seen frequently.

Although most cases of infectious Endocarditis can be treated only with with 4-6 weeks of appropriate Antibiotic but there are some absolute indications for surgery intervention. no response to antibiotic therapy and large and mobile vegetation (larger than 10 mm) septic embolization valve destruction with sever regurgitation are clear indications for surgery.

Endocarditis in dialysis dependent chronic renal faiulure are more resistent until the catheter was placed in right Atrium. Tricuspid valve Endocarditis can also seen coexisting with Right Atrium infection in this group of patients. Successful management for patients with intracardiac infection consist of complete sepsis work up with sampling of blood culture and initiating of empirical antibiotic. in Dialysis dependent patients indwelling catheter should be removed. Indication for surgery were same like other case of Endocarditis.



Acknowledgments

None

Conflict of Interest

The authors declare no conflict of interest.

References

- Berman SJ, Johnson EW, Nakatsu C, Alkan M, Chen R, Le Duc J. Burden of infection in patients with endstage renal disease requiring long term dialysis. Clin Infect Dis. 2004; 39:1747-53.
- 2. Hoseinikhah H, Moeinipour A, Esmailzadeh M, Safari H. Brucelosis aortic valve endocarditis with paravalvular abscess: case report. Iran Heart J. 2015; 16:38-41.
- 3. Moeinipour A, Abbasi M, Hoseinikhah H, Zirak N. Aortic valve endocarditis. A rare presentation of brucellosis. Iran J Cradiac Surg. 2012; 3-4:38-40.
- Beddhu S, Bruns FJ, Saul M, Seddon P, Zeidel ML. A simple comorbidity scale predicts clinical outcomes and costs in dialysis patients. Am J Med. 2000; 108:609-13.
- Boelaert JR. Staphylococcus aureus infection in haemodialysis patients. Mupirocin as a topical strategy against nasal carriage: a review. J Chemother. 1994: 6:19-24.
- 6. ter Meulen J, Bakker AB, van den Brink EN,

- Weverling GJ, Martina BE, Haagmans BL, et al. Human monoclonal antibody as prophylaxis for SARS coronavirus infection in ferrets. Lancet. 2004; 363:2139-41.
- 7. Cabell CH, Jollis JG, Peterson GE, Corey GR, Anderson DJ, Sexton DJ, et al. Changing patient characteristics and the effect on mortality in endocarditis. Arch Intern Med. 2002; 162:90–4.
- 8. Doulton T, Sabharwal N, Cairns HS, Schelenz S, Eykyn S, O'Donnell P, et al. Infective endocarditis in dialysis patients: new challenges and old. Kidney Int. 2003; 64:720–7.
- Lentino JR, Baddour LM, Wray M, Wong ES, Yu VL. Staphylococcus aureus and other bacteremias in hemodialysis patients: antibiotic therapy and surgical removal of access site. Infection. 2000; 28:355-60.
- 10. Hoseinikhah H, Moeinipour A. Tricuspid valve endocarditis in an intravenous drug abuser: a case report. J Cradiothor Med. 2015; 3:316-8.
- 11. McCarthy JT, Steckelberg JM. Infective endocarditis in patients receiving long-term haemodialysis. Mayo Clin Proc. 2000; 75:1008–14.
- 12. Tan CH, Pua U, Chia PL. Multidetector row CT diagnosis of an infected right atrial thrombus following repeated dialysis catheter placement. Br J Radiol. 2009; 82:e240-2.