

Primary Sternal Osteomyelitis: A Case Report and Review of the Literature

Zubair Hasan^{1*}, William Hanna Meldrum²

Cardiothoracic Surgeon, Department of Cardiothoracic Surgery, Westmead Hospital, Sydney, Australia
Cardiothoracic Surgeon, University of New South Wales, Sydney, Australia

ARTICLE INFO

Article type: Case Report

Article history: Received: 11 Sep 2015 Revised: 14 Nov 2015 Accepted: 11 Jan 2016

Keywords: Chest Wall Infection Complications Sternal Osteomyelitis

ABSTRACT

Primary sternal osteomyelitis is a rare clinical entity generally caused by Staphylococcus aureus or Pseudomonas aeruginosa. Although rare it carries significant morbidity including spread to mediastinal structures and even mortality. Diagnosis is generally made on clinical suspicion in a patient with and anterior chest pain and swelling, fever and raised inflammatory markers. Management is generally aggressive surgical debridement and intravenous antibiotics. Hyperbaric oxygen can be used where available and reconstructive options need to be considered in those with extensive dissection. Herein we report the case of a 55 year old male with no previous chest surgery or trauma who presented with primary sternal osteomyelitis.

► Please cite this paper as:

Hasan Z, Hanna Meldrum W. Primary Sternal Osteomyelitis: A Case Report and Review of the Literature. J Cardiothorac Med. 2016; 4(1):418-421.

Introduction

Primary sternal osteomyelitis (PSO) is a rare, yet potentially devastating presentation. Sternal osteomyelitis with underlying mediastinal infection is far more common in post-cardiac surgery patients (1). In this group, its incidence rate has been reported to be 1-2%; however, the rate of mortality ranges between 14% and 47%. This case report outlines a 55 year old male who presented with PSO and no previous chest trauma or surgery.

Case presentation

In this study, we present the case of a 55-yearold male patient, who referred to the emergency department with a two-week history of anterior chest wall pain and swelling. The patient denied any upper-aero digestive symptoms or systemic complaints. The patient's background comorbidities included chronic liver disease, chronic alcoholism, hypertension, gastroesophageal reflux and cerebral vascular diseases including cerebral haemorrhage secondary to aneurysmal rupture and right perinephric abscess.

The patient also had a positive hepatitis C status. However, he denied prior history of intravenous drug use or previous blood transfusion. The patient had history of recurrent falls due to poor mobility and residual right-sided hemiparesis as a result of two previous strokes. Moreover, the patient denied any blunt or penetrating trauma to the chest and had no previous history of cardiac surgery.

On examination, the patient's vital signs were as follows: respiratory rate of 18 bpm, blood pressure of 130/89 mmHg, irregularheart rate of 106 bpm and 36.2 °C temperature. He was cachectic and had an obvious anterior chest wall deformity, associated with marked swelling and overlying skin erythema (Figure 1). A tender fluctuant

**Corresponding author:* Zubair Hasan, Department of Cardiothoracic Surgery, Westmead Hospital, Sydney, Australia. Tel: +61 413 329 011; Email: zubairhasan112@hotmail.com,

© 2016 mums.ac.ir All rights reserved.

This is an Open Access article distributed under the terms of the Creative Commons Attribution License (http://creativecommons.org/licenses/by/3.0), which permits unrestricted use, distribution, and reproduction in any medium, provided the original work is properly cited.

mass measuring approximately 20cm x 10cm was also palpable. Initial investigations revealed a white blood cell count of 11.3x10⁹/L and an elevated C-reactive protein (CRP) level of 70 mg/L. Chest computed tomography (CT) scan demonstrated an 18 mm discontinuity in the mid-sternum with associated soft tissue collection with anterior and retrosternal extension to both pectoralis muscles and the anterior pericardium, respectively (Figure 2). Blood cultures were taken and the patient was commenced empirically on vancomycin and tazocin due to past history of *Methicillinresistant Staphylococcus aureus (MRSA)*.

Subsequently, an incision was made and drainage of the collection, demonstrating a large volume of purulent fluid with significant bilateral extension to both pectoralismuscles and the retrosternal region, was performed. Wound cultures were taken, and bone and soft tissue fragments were sent for histopathological examinations.

Post-operatively, the wound was left open and was packed with betadine-soaked gauze to promote granulation and healing. The patient was initially transferred to the high-dependency unit, and intravenous antibiotics and daily dressing changeswere continued. Blood and wound cultures, taken on presentation and intraoperatively, demonstrated *Methicillinsensitive Staphylococcus aureus*, and the patient was switched accordingly to intravenous flucloxacillin. Tissue histopathology failed to present evidence of underlying malignancies.

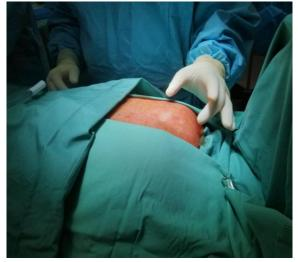

Figure 1. Patient prior to incision and drainage: marked deformity of anterior chest wall with overlying erythema and swelling

On day 10 of admission, patient was returned to the operating theatre for further washout due to ongoing haemorrhage. Transthoracic echocardiogram was used to determine any evidence of endocarditis, which was not detected. The patient was discharged from our facility after two weeks of intravenous antibiotics, with a peripherally inserted central catheter insitu for four weeks of intravenous flucloxacillin.

Discussion

Gill and Stevens reported two cases of PSO in 1989 and conducted a literature review, reporting

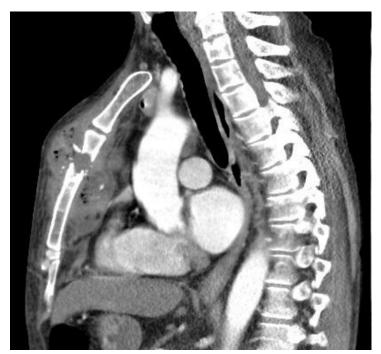

Figure 2. Sagittal computed tomography scan demonstrating a ~18mm discontinuity in the sternal body with associated soft tissue collection: anteriorly, fluid and gas collections were visualised underlying both pectoralis muscles, whilst posteriorly, the collection is extending to the anterior mediastinum adjacent to the pericardium

55 cases of this condition (1). A review of the English-language literature has yielded 46 reported cases since 1989. In the pre-antibiotic era, Wilkensy and Samuels estimated the mortality rate of this disease to be 27% (2). PSO has been reported to occur in all age groups, including the infant and paediatric populations (3, 4). In both padiatric and adult populations, sternal osteomyelitis typically occurs secondary to sternotomy or trauma.

PSO has been described as a disease occurring predominantly due to haematogenous spread in the setting of intravenous drug use and immunodeficiency (5). PSO may also occur in the setting of contiguous spread from the adjacent structures. When PSO occurs as primary osteomyelitisin children, it is usually due to Staphylococcus aureusor or Salmonella in children with sickle cell disease (6). In adults, PSO most commonly occurs due to Staphylococcus aureus or Pseudomonas aeruginosa and is estimated to account for approximately 0.3% of all cases of osteomyelitis (7). Although rare, immigration has been introduced as a cause of tubercular PSO (10); moreover, this condition has been reported in endemic parts of the world (8-11). Aspergillus(12), Nocardia nova(13) and Actinomycesisraelii(14) are rare pathogens which have been reported in PSO.

Clinical presentation and diagnosis

PSO in an unusual presentation, which is observed in immunocompromised patients, although in rare cases, it has been reported in patients with no known risk factors. Diagnosis of PSO should be based on clinical suspicion in patients with evidence of overlying inflammation (pain, swelling and erythema) with known risk factors such as immunodeficiency, intravenous drug use or a history of chest trauma.

A complete examination should be performed in case distal seeding of infection is described (15). Blood samples should be obtained for culture, identification of inflammatory markers, sensitivity testing, basic metabolic panel, complete blood count, electrolyte count, urinalysis (urea and creatinine) and liver function tests. Imaging findings on chest X-ray are usually subtle and CT scanning should be performed to assess the extent of sternal disease and soft tissue involvement. Additional bone imaging modalities have been advocated if available (16); however, in the present case, further imaging would have added little value.

Treatment and management

Localised cases have been conservatively treated with intravenous antibiotics. Nevertheless, the mainstay treatments are incision and drainage and early surgical debridement, in addition to antimicrobial therapy. Hyperbaric oxygen therapy has also been suggested to accelerate recovery and wound healing, thereby, eliminating the need for further reconstructive procedures (17).

Since PSO is less aggressive relative to secondary sternal osteomyelitis, aggressive debridement is not required (18). Accordingly, it has been suggested that keeping the posterior periosteum intact is desirable to prevent the spread of infection to the mediastinum and to allow new bone formation and stability (18, 19). Preservation of the periosteum may not be possible, as the infective process may not leave it intact, as presented in our case.

For cases requiring extensive debridement, reconstructive options must also be borne in mind. Local rotational flaps such as pectoralis major myocutaneous pedicle flapcan be used for reconstruction in such cases (8, 9).

Complications

The complications of PSO include local abscess formation, sepsis and distal haematogenous spread (15). Delayed presentation may lead to chronic sinus tract or fistula formation, which indicates the need for further debridement and eventual surgical repair (10).

Conclusion

PSO is a rare and insidious presentation which can therefore be missed without appropriate clinical suspicion. We presented the case of a 55year-old male with PSO and outlined a treatment approach consisting of surgical debridement and antibiotic therapy. PSO should be borne in mind as a cause of anterior chest pain and swelling in a febrile patient.

Conflict of Interest

The authors declare no conflict of interest.

References

- 1. Gill EA Jr, Stevens DL. Primary sternal osteomyelitis. West J Med. 1989; 151:199-203.
- 2. Wilensky AO, Samuels SS. Osteomyelitis of the sternum. Ann Surg. 1926; 83:206-16.
- Upadhyaya M, Keil A, Thonell S, Orford J, Burgner D. Primary sternal osteomyelitis: a case series and review of the literature. J Pediatr Surg. 2005; 40:1623-7.
- 4. Pettas NS, Apostolopoulos AP, Flieger I, Leonidou O. Primary sternal osteomyelitis in a 40 days old infant: a case report and review of the literature. Cases J. 2009; 2:1704-9.
- 5. Biesecker GL, Aaron BL, Mullen JT. Primary sternal osteomyelitis. Chest. 1973; 63:236-8.
- Narchi H. Primary sternal osteomyelitis in children with sickle cell disease. Pediatr Infect Dis J. 1999; 18:940-2.

- 7. Boll KL, Jurik AG. Sternal osteomyelitis in drug addicts. J Bone Joint Surg Br. 1990; 72:328-9.
- 8. Choi H, Lee CJ, Lee KJ, Moon KD. Primary tubercolous osteomyelitis of the sternum. J Cardiovasc Surg. 2001; 42:841-3.
- 9. Sarlak AY, Gundes H, Gundes S, Alp M. Primary sternal tuberculosis: a rare unhealed case treated by resection and local rotational flap. Thorac Cardiovasc Surg. 2001; 49:58-9.
- Vasa M, Ohikhuare C, Brickner L. Primary sternal tuberculosis osteomyelitis: a case report and discussion. Can J Infect Dis Med Microbiol. 2009; 20:e181-4
- 11. Singal R, Singh P, Mittal A, Gupta S, Singla S, Kenwar DB. Primary sternal tuberculous ulcer with dissemination to the bone marrow: a clinical rarity. Ann Saudi Med. 2011; 31:542-5.
- 12. Bianchi R, Chekikian G, Ciboddo G, Ciceri F, Sbriscia Fioretti E, Rugarli C. Primary sternal osteomyelitis by Aspergillus fumigatus. Br J Rheumatol. 1994; 33:994-5.

- 13. Baraboutis IG, Argyropoulou A, Papastamopoulos V, Psaroudaki Z, Paniara O, Skoutelis AT. Primary sternal osteomyelitis caused by Nocardia nova: case report and literature review. Braz J Infect Dis. 2008; 12:257-9.
- 14. Pinilla I, Martin-Hervas C, Gil-Garay E. Primary sternal osteomyelitis caused by Actinomyces israelii. South Med J. 2006; 99:96-7.
- 15. Platt MA, Ziegler K. Primary sternal osteomyelitis with bacteremia and distal seeding. J Emerg Med. 2012; 43:e93-5.
- 16. Mittapalli MR. Value of bone scan in primary sternal osteomyelitis. South Med J. 1979; 72:1603-4.
- 17. de Nadai TR, Daniel RF, de Nadai MN, da Rocha JJ, Feres O. Hyperbaric oxygen therapy for primary sternal osteomyelitis: a case report. J Med Case Rep. 2013; 7:167-74.
- 18. Lin JC, Miller SR, Gazzaniga AB. Primary sternal osteomyelitis. Ann Thorac Surg. 1996; 61:225-7.
- 19. Classen JA, Dales RL, Davies RS. Primary sternal osteomyelitis. South Med J. 1987; 80:1059-60.