

http://jctm.mums.ac.ir

Cystic Lung Disease in a Young Man

Reza Bagheri¹, Shahrzad M.Lari^{2*}

¹ Thoracic Surgeon, Lung Disease Research Center, School of Medicine, Mashhad University of Medical Sciences, Mashhad, Iran.

² Pulmonologist, Lung Disease Research Center, School of Medicine, Mashhad University of Medical Sciences, Mashhad, Iran

ARTICLEINFO	ABSTRACT

Article type: Image in Cardio-Thoracic Medicine

Article history: Received: 12 Jan 2018 Revised: 29 Jan 2018 Accepted: 12 Feb 2018

Keywords: Cystic Lung Disease Diagnosis Follow up dyspnea secondary to spontaneous pneumothorax. He had history of spontaneous pneumothorax 2 years ago. He was active cigarette smoker (10 pack/year). The family history was unremarkable for lung diseases. Additionally, he had no systemic complaints. The lung HRCT revealed multiple bizarre-shaped cysts distributed in both lungs with more severe involvement of upper and middle parts (Figure 1). Since the HRCT findings were characteristic and he was smoker, the diagnosis of pulmonary langerhans cell histiocytosis (PLCH) was proposed. Small chest tube was inserted in left side and after 5 days it was easily removed.

A 32-year-old man was admitted in the Emergency Department with acute

He was recommended to quit smoking and close follow-up.

▶ Please cite this paper as:

Bagheri R, M.Lari Sh. Cystic Lung Disease in a Young Man. J Cardiothorac Med. 2018; 6(1): 273.

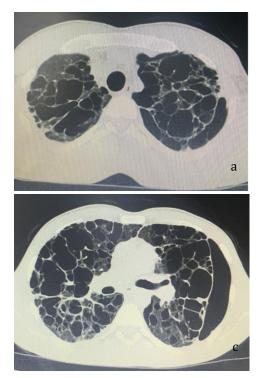

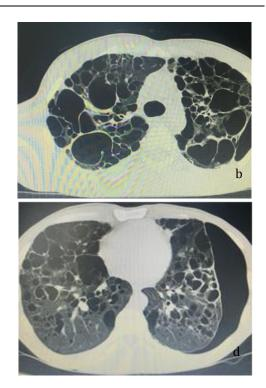

Figure 1 (a, b, c, d). Multiple bizarre-shaped pulmonary cysts in both lungs with more involvement of upper and mid zones and left side pneumothorax

^{*}*Corresponding author:* Shahrzad M.Lari, Lung Disease Research Center, School of Medicine, Mashhad University of Medical Sciences, Mashhad, Iran. Tel and Fax: +985138402972; Email: larish@mums.ac.ir © 2018 *mums.ac.ir* All rights reserved.

This is an Open Access article distributed under the terms of the Creative Commons Attribution License (http://creativecommons.org/licenses/by/3.0), which permits unrestricted use, distribution, and reproduction in any medium, provided the original work is properly cited.